



ORIGINAL RESEARCH ARTICLE

The diagnostic accuracy of the mobile phone teledermatology

Hamza Yildiz^{1*}, Memet Ersan Bilgili¹, Hasan Aktug Simsek²

¹ Department of Dermatology, Yunus Emre Government Hospital, Turkey

² Department of Pathology, Eskisehir Yunus Emre Government Hospital, Turkey

Abstract: The positive predictive value (PPV) of smart mobile phone teledermatology is not known. The main purpose of the present study was to investigate the sensitivity and positive predictive values (PPVs) of smart mobile phone teledermatology. Over a period of 6 months, up to three clinical and dermatoscopic images were obtained of 67 skin lesions from 67 patients using a mobile phone camera and standard pocket dermatoscopy device. Out of the 67 patients, 44 were men (65.67%) and 23 were women (34.32%). The mean age of the patients was 39.56±22.19 years (ranging from 18 to 92). The majority of the lesions (71.64%; n=48) were benign, while 11.94% (n=8) of the biopsies were premalignant and 16.41% (n=11) of the lesions were malignant. The sensitivity for the diagnosis of benign, premalignant, and malignant lesions were 93.8%, 100%, and 100%, respectively. PPVs for the diagnosis of benign, premalignant, and malignant lesions were 93.8%, 100%, and 100%, respectively. The sensitivity and PPVs of all lesions were 95.9% and 95.7%. The accuracy of the teledermatologic consultation with a mobile phone is very high. We therefore think that it can be a cost effective and useful method in the consultation at distance.

Keywords: skin lesions; smart mobile phone; teledermatology; teledermatology

Citation: Yildiz H, Bilgili ME, Simsek HA, The diagnostic accuracy of the mobile phone teledermatology. *J Surg Dermatol* 2022; 7(1): 178; <http://dx.doi.org/10.18282/jsd.v7.i1.178>.

*Correspondence to: Hamza Yildiz, Department of Dermatology, Yunus Emre Government Hospital, Turkey; hamzayildiz@gmail.com

Received: 23rd September 2021; **Accepted:** 4th November 2021; **Published Online:** 24th November 2021

Introduction

Dermatoscopy ensures better visual image of deeper structures of the skin. Nowadays, it is commonly used and widely accepted screening device in dermatology^[1]. To overcome the problem of maldistribution of dermatologist, teleconsultation technologies (teledermatology with or without teledermatology) are being used^[2]. Teledermatology improves the diagnostic accuracy for pigmented or non-pigmented skin lesions^[3].

Digital dermatoscopy systems, attached high-end digital cameras and computer are expensive. These complex and expensive techniques may not importantly upgrade management plans and diagnosing. They are also not yet easily approachable. Currently, standard pocket dermatoscopy tools and mobile camera phones are widely distributed, easily available, cheap, reachable, and effective^[1,4,5].

In this study, we assessed the sensitivity and positive

predictive values (PPVs) of mobile teledermatology (using a mobile camera phone and standard pocket dermatoscopy device).

Methods

This study was a prospective, open-label, non-randomized controlled clinical study of the diagnostic accuracy of mobile teledermatology. Ethical approval was obtained from Eskisehir Osmangazi University Clinical Research, Ethical Committee (September 26, 2012; protocol no., 2012/272) for this study. The study period was from January 2015 to December 2015. The study protocol complied with the ethical guidelines of the Declaration of Helsinki of the World Medical Association.

Patients were selected randomly from the outpatient clinic at the department of dermatology, Eskisehir Military Hospital, Eskisehir, Turkey. Patients with suspicious skin lesion deemed to need a biopsy or excision were included to study.

Clinical and dermatoscopic figures of each lesion and clinical information were sent to a teledermatologist for decision-making.

Clinical information form

Clinical information (patient history, sex, age, location and lesion onset *etc.*) were written in the standard information form for each patient. This form contained clinical information such as age, sex, presenting complaint (does it itch, burn, and hurt?), brief summary of patient's lesion history, localization, onset time (when did it start?), dissemination pattern of the lesion, provocative factor, previous treatment(s), occupation, additional findings, skin types, personal and family history of skin cancer.

Clinical and dermatoscopic images

Clinical and dermatoscopic images of the lesions were obtained for each lesion (**Figure 1**). Standard guidelines and previous studies were followed for digital imaging. Two macro images (distance and close-up) at 8.0 megapixel resolutions (4320 X 3240 pixels), 180 dpi (dots per inch), Joint Photographic Experts Group (JPEG) format were obtained for each lesion using a mobile phone (Galaxy Note 4, Samsung). Two dermatoscopic images were also taken for each lesion with the same mobile phone and a lens attachment (Dermlite DL1, 3Gen Inc).



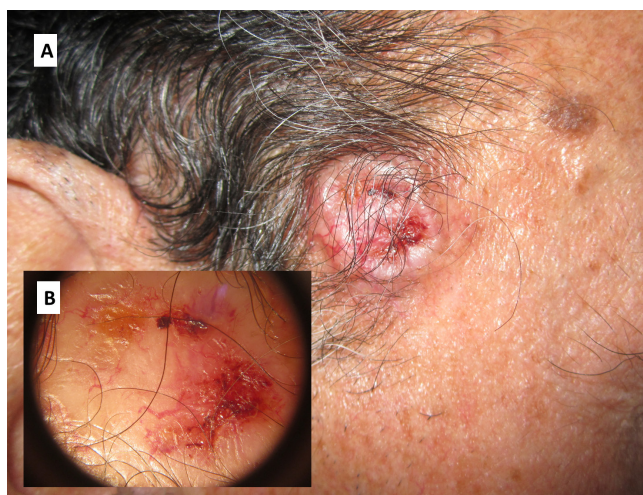

Figure 1. A: A macro image (close-up) of a basal cell carcinoma B. Dermatoscopic image of the same lesion with the same smart mobile phone and a lens attached.

The standard information forms and clinical and dermatoscopic images of the lesions were sent to teledermatologist.

The teledermatologist reported one primary and one differential diagnosis. The results were then compared with a gold standard data to evaluate the teledermatology method. In the present study, not only face-to-face examination but also histopathology was used as a gold standard data. The positive predictive values (PPVs) and

sensitivity of the smart mobile phone teledermatology were calculated.

The sensitivity is the probability of the physicians certainly identifying all of the positive diagnosis of a skin lesion. It is described as true positive (TP) / [TP + false negative (FN)]. (**Table 1**)^[6].

The PPV is more important than the sensitivity, in clinical setting. It is described as TP / [(TP + false positive (FP))] (**Table 1**). The sensitivity does not foresee the proportion of accuracy of a particular doctor's diagnosis but the PPV determines the proportion of trueness attributed to a medical doctor particular^[6].

Statistical analysis

Data were entered into an Excel spreadsheet and analysed with the statistical Package for SPSS 11.0 statistical software (SPSS Inc., Chicago, IL). The normal distribution of the quantitative data was tested by using the Shapiro-Wilk test. The Mann-Whitney U test was used for quantitative data without normal distribution. The Chi-square test was used to compare qualitative data. A P value less than 0.05 was assessed statistical significant. The data are represented as the mean values \pm standard deviation (SD).

Results

Sixty seven patients with 67 skin lesions were enrolled in the study. Data were collected from January 1, 2015, to December 1, 2015. The average age of these participants was 39.56 ± 22.19 (between the age of 18-92) years. Of the 67 patients, 23 were women (34.32%) and 44 were men (65.67%). The average age of the women was 43.60 ± 2.43 (between the age of 10-86) years. The average age of the men was 37.45 ± 2.09 (between the age of 18-92) years. The average duration of the malignant, premalignant and benign skin lesion were 4.60 ± 5.61 (ranging from 1 to 20), 4.75 ± 2.71 (ranging from 3 to 10), and 10 ± 7.33 (ranging from 0.25 to 35) years, respectively. The average age of all skin lesions was 8.96 ± 7.21 (ranging from 0.25 to 35) years.

One malignant melanoma (MM), 9 basal cell carcinomas (BCC), 1 squamous cell carcinoma (SCC), 4 keratoacanthomas, 2 actinic keratoses, 2 dysplastic nevi, 5 seborrheic keratoses, 39 nevi and 4 other benign skin lesions (2 dermatofibromas, lentigo simplex, and trichoepithelioma) were included in the study group. The histopathologic diagnoses are shown in the **Table 2**.

Based on whether the lesions were malignant, premalignant or benign, lesions divided into 3 subgroups. BCCs, SCCs and MMs were deemed malignant lesions. Keratoacanthomas, actinic keratoses and dysplastic nevi were classified as premalignant lesions. Nevi, lentigo simplex, trichoepitheliomas, seborrheic keratoses, and dermatofibromas were deemed benign lesions. The majority of the lesions (71.64%; n=48) were benign, while 11.94% (n=8) of the biopsies were premalignant and 16.41% (n=11) of the lesions were malignant (**Table 2**). BCC was the most common malignancy (13.43; n=9) in the present study.

Localizations of the lesions are shown in **Table 3**. The

Table 1. Diagram demonstrating how the sensitivity, specificity, positive predictive value and negative predictive value are related.

		Condition (as determined by "Gold standard") (Face-to-face examination with histopathological diagnosis)		
		Condition Positive	Condition Negative	
Test Outcome	Test Outcome Positive	True Positive (TP)	False Positive (FP)	Positive predictive value: TP / (TP + FP)
(Diagnosis of the teledermatologist)	Test Outcome Negative	False Negative (FN)	True Negative (TN)	Negative predictive value: TN / (FN + TN)
		Sensitivity: TP / (TP + FN)	Specificity: TN / (FP + TN)	

Table 2. Histopathologic diagnoses of the lesions are represented.

Histopathological Diagnoses	n	%
Malignant (total)	11	16.41
➤Malignant melanoma	1	1.49
➤Basal cell carcinoma	9	13.43
➤Squamous cell carcinoma	1	1.49
Premalignant (total)	8	11.94
➤Keratoacanthoma	4	5.97
➤Dysplastic nevus	2	2.98
➤Actinic keratosis	2	2.98
Benign (total)	48	71.64
➤Nevus (total)	39	58.20
●Intradermal nevus	28	41.79
●Compound nevus	5	7.46
●Junctional nevus	4	5.97
●Blue nevus	2	2.98
➤Seborrheic keratosis	5	7.46
➤Other benign skin lesions*	4	5.97
Total	67	100

Table 3. Localizations of the lesions are shown.

Histopathological Diagnosis	Head and neck	Chest, abdomen, and back	Lower extremity	Upper extremity
Malignant melanoma	1	-	-	-
Basal cell carcinoma	8	1	-	-
Squamous cell carcinoma	1	-	-	-
Keratoacanthoma	4	-	-	-
Dysplastic nevus	-	-	1	1
Actinic keratosis	1	-	1	-
Seborrheic keratosis	4	-	-	1
Nevus	26	11	1	1
Other skin lesions	2	-	1	1

PPVs and the sensitivity values for benign premalignant, and malignant skin lesions are shown in **Table 4**.

Table 4. The sensitivity values and the PPVs for malignant, premalignant, benign skin lesions and all lesions are represented.

	Sensitivity (%)	PPV (%)
✓Malignant	100	91.6
✓Premalignant	100	80
✓Benign	93.8	100
✓All lesions	95.5	95.7

Discussion

TD has been successfully used for remote diagnosis and consultation^[7,8]. Moreno-Ramirez *et al.*^[9] have reported that store-and-forward TD is an effective, accurate, reliable and valid approach for routine management of patient referrals dermatology clinics. Dermatoscopy is the most widely accepted and most frequently used screening tool in dermatology as it allows better visualization of deeper structures of the skin^[1]. Previous studies have demonstrated that dermatoscopy improves the diagnostic accuracy for pigmented melanocytic and non-melanocytic skin lesions^[3].

The ability to diagnose and assess benign skin lesions accurately and to distinguish them from malignant skin lesion is vital. Perednia reported that primary care physicians had uncertainty regarding management of more than one in three patients with dermatological lesions. Perednia assessed that it is notable that just one-tenth of these patients was sent the referral^[1,10]. TD is a very important method because it is shortening the waiting intervals to the surgical treatment, avoiding unnecessary visit to the hospital, and overcoming the some other problems such as geographic maldistribution and lack of dermatologist^[11].

We believe that TD methods should rely on low-cost, simple and high-sensitivity diagnostic procedures. Digital dermatoscopy systems, attached high-end digital cameras and computer are expensive. They are also not yet easily approachable^[1]. Currently, standard pocket dermatoscopy tools and mobile camera phones are widely distributed, easily available, cheap, reachable, and effective^[1,4].

Senel *et al.* investigated the contribution to the management and reliability of the diagnosis of non-melanocytic skin tumors (150 patients). They found that the reliability (kappa) enhanced dramatically when dermatoscopy was added ($p < 0.05$). The accuracy of diagnosis was dramatically enhanced by the additional of dermatoscopic figures, from 85% to 94% for dermatologist A and from 88% to 95% for dermatologist B^[11]. Kromer *et al.* assessed 113 skin tumours using mobile phone camera. They compared mobile teledermatology

with histopathologic results. The both groups showed equally high sensitivity. The sensitivity of benign non-melanocytic, benign melanocytic, malign non-melanocytic, and malignant melanocytic lesions were 76%, 87%, 97%, and 100%, respectively. They reported clinical and dermoscopic tele-evaluations and reported that clinical image tele-evaluation might be the method of choice for mobile tumour screening (kappa, 0.84)^[1]. Wu *et al.* used smart mobile phone in 29 patients with atypical nevi. The diagnostic concordance was 0.87 (Kappa). They suggested that mobile eledermatology is feasible and effective as a method for short-term monitoring of clinically atypical nevi^[3]. Alexander *et al.* investigated the accuracy of TD (dermatologist 1; 50.7, dermatologist 2; 60.9%) and face-to-face (66.7%) dermatological examinations. They assessed that mobile teledermatology solution may be useful as a triage tool^[4].

The negative predictive value (NPV) is the rate of patients with negative test results who are truly diagnosed. The PPV is the rate of patients with positive test outcomes who are truly diagnosed^[12]. Guggenmoos-Holzmann *et al.* and Har-Shai *et al.* recently stated that the PPV is the suitable and objective illustrator of clinical diagnoses. The PPV is more patient-focused and is often more relevant to patient care^[13,14]. The PPVs and sensitivity values for benign skin lesions (100%, 93.8%), premalignant (80%, 100%), and malignant (91.6%, 100%) were very high in the present study.

These studies suggested that the diagnostic accuracy proportions of teledermatology with mobile phone were high. It can be used by primary physicians in daily practice.

Our study has some limitations. Changes in the staff may have affected the pathological diagnosis though the pathological assessments were performed by experienced pathologists in this study. Our pathologist was a dermatopathologist. The small number of lesions was another limitation of the study. We enrolled only the patients with suspicious skin lesion deemed to need a biopsy or excision.

In conclusion, the accuracy of the teledermatoscopic consultation with a mobile phone is very high. We therefore think that it can be a cost effective and useful method in the consultation at distance.

Conflict of interest

The authors declare that there is no conflict of interest.

Funding

This research received no specific grant from any funding agency in the public, commercial, or not-for-profit sectors.

References

1. Kromer S, Fröhlich J, Campbell TM, Massone C, Schwantzer G, *et al.* Mobile teledermatology for skin tumour screening: Diagnostic accuracy of clinical and dermoscopic image tele-evaluation using cellular phones. *Br J Dermatol* 2011; 164(5): 973–979. doi: 10.1111/j.1365-2133.2011.10208.x.
2. Dekio I, Hanada E, Chinuki Y, Akaki T, Kitani M, *et al.* Usefulness and economic evaluation of ADSL-based

- live interactive teledermatology in areas with shortage of dermatologists. *Int J Dermatol* 2010; 49(11): 1272–1275. doi: 10.1111/j.1365-4632.2010.04572.x.
3. Rosendahl C, Tschandl P, Cameron A, Kittler H. Diagnostic accuracy of dermatoscopy for melanocytic and nonmelanocytic pigmented lesions. *J Am Acad Dermatol* 2011; 64(6): 1068–1073. doi: 10.1016/j.jaad.2010.03.039.
 4. Börve A, Terstappen K, Sanberg C, Paoli J. Mobile teledermoscopy-there's an app for that! *Dermatol Pract Concept* 2013; 3(2): 41–48. doi: 10.5826/dpc.0302a05.
 5. Massone C, Hofmann-Wellenhof R, Ahlgrimm-Siess V, Gabler G, Ebner C, Soyer HP. Melanoma screening with cellular phones. *PLoS One* 2007; 2(5): e483. doi: 10.1371/journal.pone.0000483.
 6. Bilgili ME, Yildiz H, Cengiz BP, Saydam IM. Effect of preoperative evaluation by a dermatologist on diagnostic accuracy. *Dermatol Surg* 2014; 40(12): 1402–1408. doi: 10.1097/DSS.000000000000168.
 7. Wu X, Oliverias SA, Yagerman S, Chen L, DeFazio J, *et al.* Feasibility and efficacy of patients-initiated mobile teledermoscopy for short-term monitoring of clinically atypical nevi. *JAMA Dermatol* 2015; 151(5): 489–496. doi: 10.1001/jamadermatol.2014.3837.
 8. Yildiz H, Abuaf OK, Bilgili ME. The use of teledermatology in daily practices among dermatologist in Turkey. *Turk J Dermatol* 2014; 8: 7–11. doi: 10.4274/tdd.1526.
 9. Moreno-Ramirez D, Ferrandiz L, Ruiz-de-Casas A, Nieto-Garcia A, Moreno-Alvarez P, *et al.* Economic evaluation of a store-and-forward teledermatology system for skin cancer patients. *J Telemed Telecare* 2009; 15(1): 40–45. doi: 10.1258/jtt.2008.080901.
 10. Prednia DA, Allen A. Telemedicine technology and clinical applications. *JAMA* 1995; 133: 171–174. doi:10.1001/jama.1995.03520300057037.
 11. Şenel E, Baba M, Durdu M. The contribution of teledermatoscopy to the diagnosis and management of non-melanocytic skin tumours. *J Telemed Telecare* 2013; 19(1): 60–63. doi: 10.1177/1357633X12474961.
 12. Altman DG, Bland JM. Diagnostic tests 2: Predictive values. *BMJ* 1994; 309(6947): 102. doi: 10.1136/bmj.309.6947.102.
 13. Har-Shai Y, Hai N, Taran A, Mayblum S, Barak A, *et al.* Sensitivity and positive predictive values of presurgical diagnosis of excised benign and malignant skin tumors: A prospective study of 835 lesions in 778 patients. *Plast Reconstr Surg* 2001; 108(7): 1982–1989. doi: 10.1097/00006534-200112000-00022.
 14. Guggenmoos-Holzmann I, van Houwelingen HC. The (in) validity of sensitivity and specificity. *Stat Med* 2000; 19: 1783–1792. doi: 10.1002/1097-0258(20000715)19:13<1783::AID-SIM497>3.0.CO;2-B.